

Image Corner

39 year old child.

What is the most likely clinical history and presentation?

What other non-trauma causes?

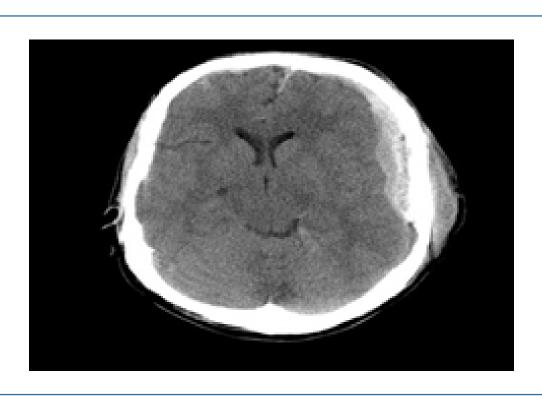

The CT scan shows left sided fronto parital acute subdural hemorrhage

Clinical history trauma, reduced GCS (note the mild midline shift) and scalp hematoma are clinical clues; in the absence of trauma – coagulopathy need to be excluded.

Dr. Anbarasu