

## Image Corner

Identify the abnormality in left hip joint!



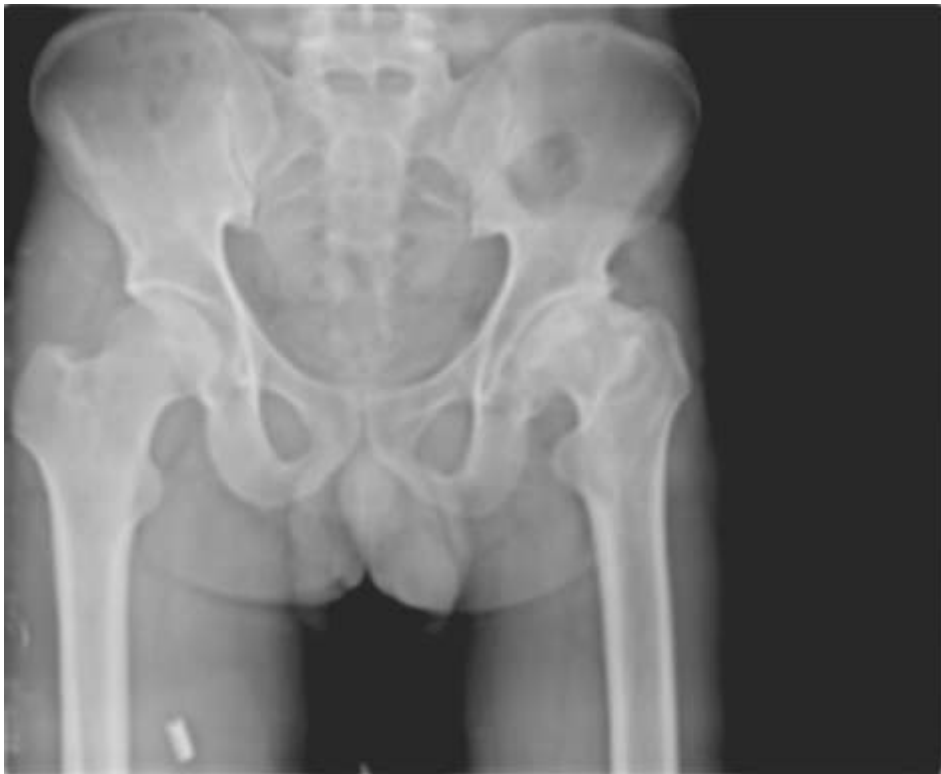

- Femoral head appears irregular with flattening.
- Acetabulo-femoral joint space narrowing noted.
- Sclerosis and degenerative changes seen in the head of femur
- Sclerosis and irregularity seen in the acetabular margin.
- Avascular necrosis

*Dr. P. Muthaiah*  
*Professor of Radiodiagnosis at*  
*Saveetha Medical College Chennai*