

Image Corner

Identify the Normal variant!



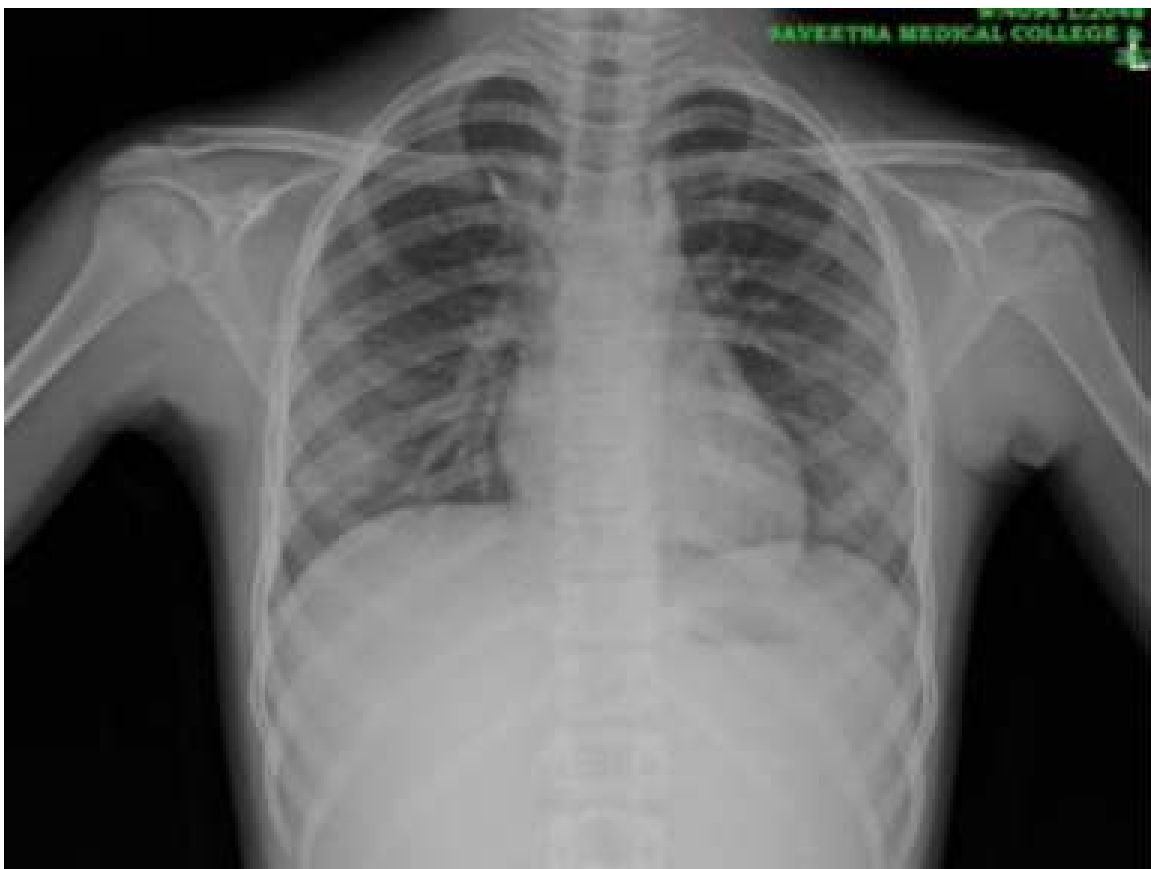

- Incidental finding of azygos fissure seen in the right upper lobe containing the azygos vein consistent with azygos lobe.
- The lungs are otherwise clear.
- Azygousfissure

Dr. P. Muthaiah
Professor of Radiodiagnosis at
Saveetha Medical College, Chennai