

Image Corner

What is the abnormality in this Hystero Salphingo Gram (HSG)?

- **FINDINGS**
- Persistent contrast opacification of bilateral fallopian tubes noted till the distal aspect (likely up to the infundibulum on the left and Ampulla on the right).
- No peritoneal spillage of contrast seen bilaterally.

Bilateral tubal block with no evidence of contrast spillage.



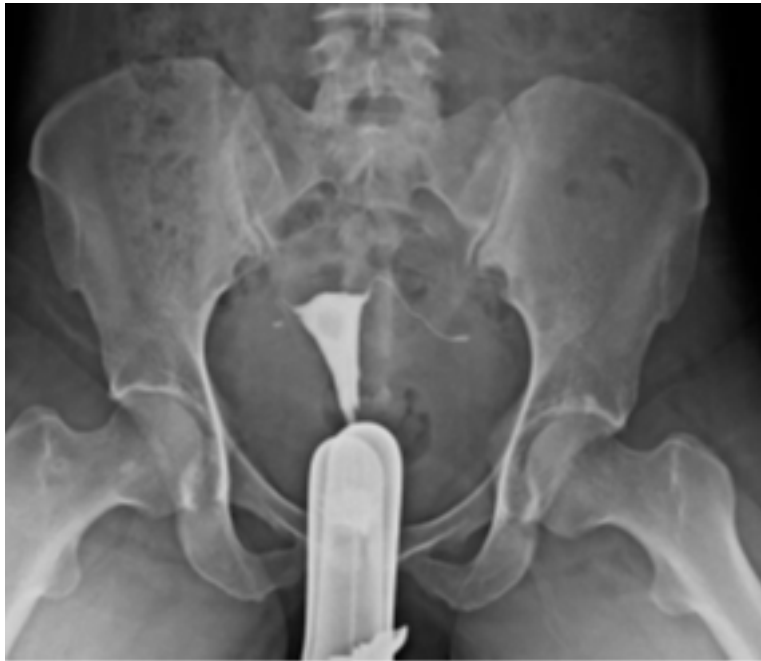

Dr. Muthiah