

In Dermatology

- **Precipitating factors:** Irritant contact dermatitis: Urine (ammonia), feces, infection with bacteria, Candida, and yeasts. Other skin disorders: Psoriasis, atopic dermatitis
- **Clinical feature:** Erythema vesicles oozing scaling. Affects convexities—pubis, thighs, and buttocks "Tidemark dermatitis"—erythematous border sparing depths of flexures Infantile gluteal granuloma is a variant (see picture below)
- Differential Diagnosis: Intertrigo
- **Treatment:** Advice, counselling, Topical emollients, Antibiotics, antifungals, mild steroid.

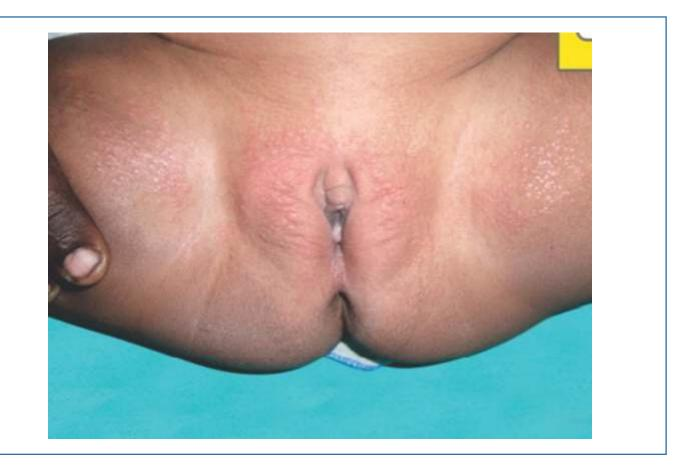

Erythema, vesicles, oozing, and scaling affecting the convexities sparing depths of flexures in napkin dermatitis.

Prof. Jayakar Thomas, Dermatologist, Chennai